Case 1

- Ma. Sagar, 11yr/ boy
- Nov' 05 h/o partial seizures since 1 month
- headache & vomiting since 2 days
- CT brain 12.11.05 hyperdense lesion in sellar region with thin rim of calcification
- MRI 13.11.05 suprasellar SOL hypointense on T1 & hyperintense on T2 with e/o bleed
- Sx 17.12.05 Rt basifrontal craniotomy with Bx of hypothalamic SOL
- Post op Uneventful
- HPR low grade Astro

- Discussed in JNOM radiologically LGG & pathologically poor quality slides s/o JPA
- Planned for RT, but patient wanted T/t at native place – reffered
- March 06 comes back without taking RT
- MRI 18.03.2006
- Discussed in JNOM lesion does not seem to arise from any optico-chiasmal-hypothal structure although in close vicinity to rt optic nerve. Lesion regressed significantly in size, probably it was a benign cyst. Slides were of suboptimal quality with very scanty tissue.
- Plan to do high resolution MRI
- MRI 28.03.06

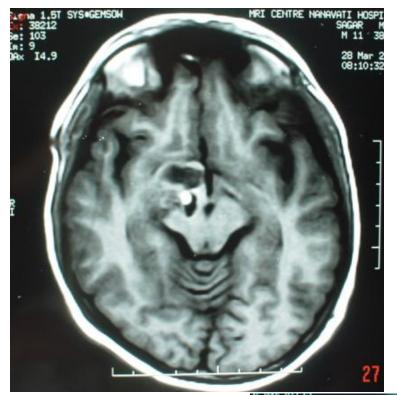

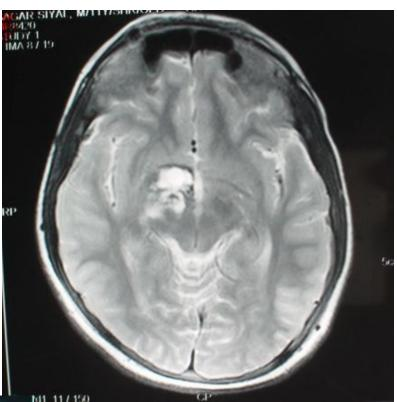

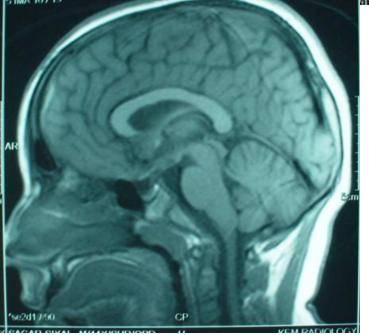

Post op 3 mths 18.03.2006

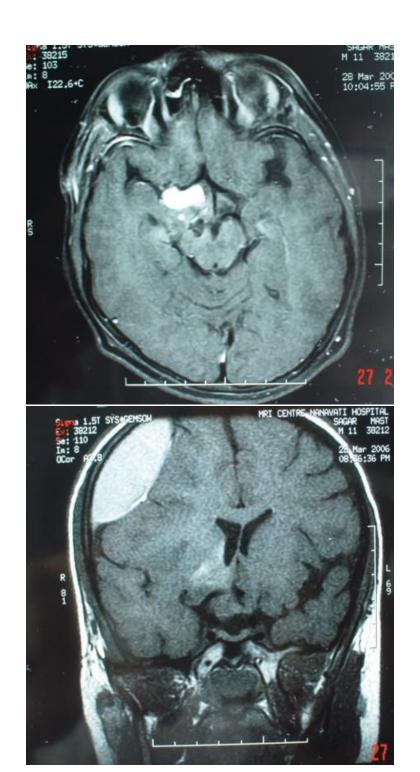

Post op 3 mths 23.03.2006

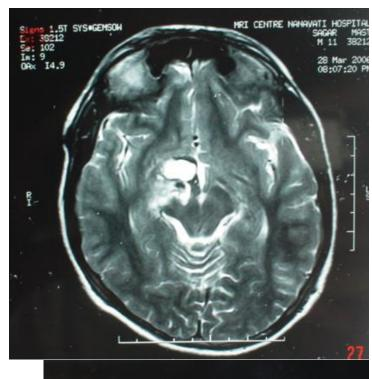

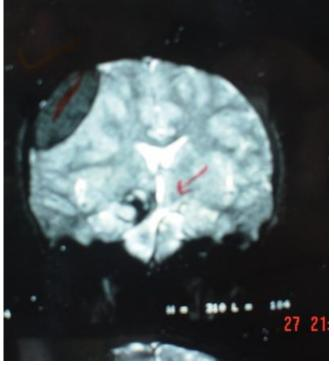

Aug 06 – clinically, symptomatically controlled

- MRI 06.09.2006
- At present patient is asymptomatic without any neurological deficits on Tab Eptoin 100mg BD

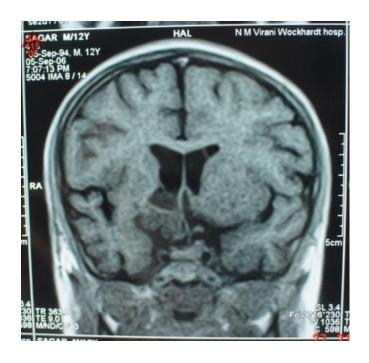

Post op 9 mths 05.09.2006

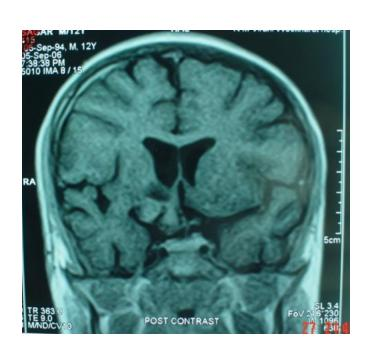

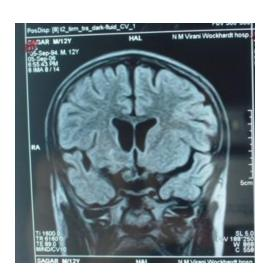

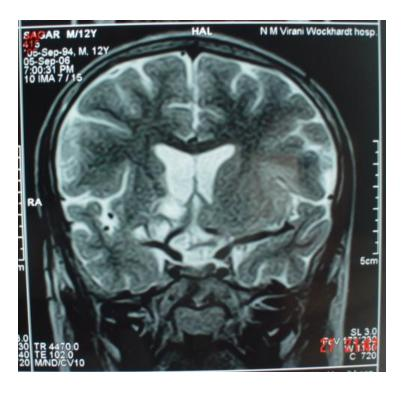

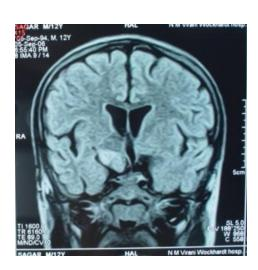

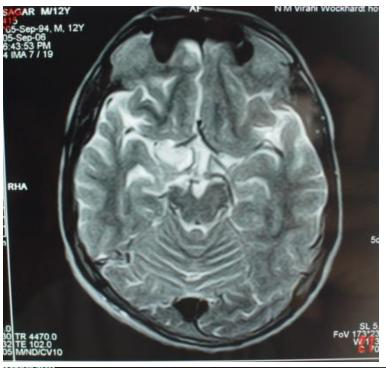

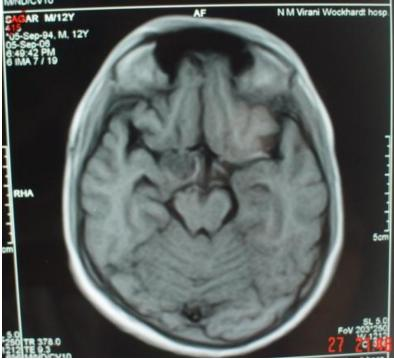

Post op 9 m 05.09.2006

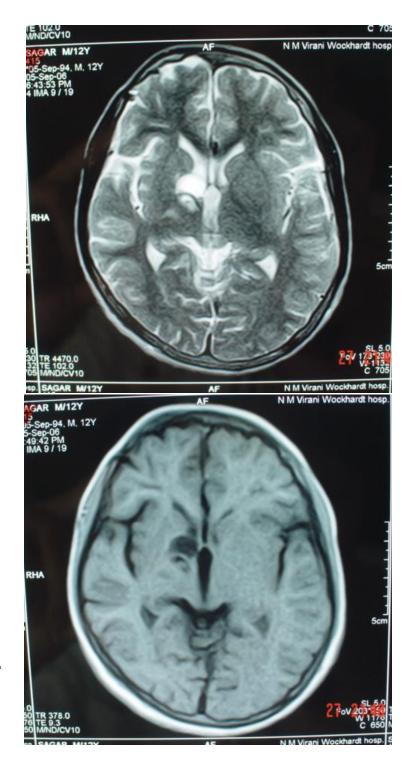

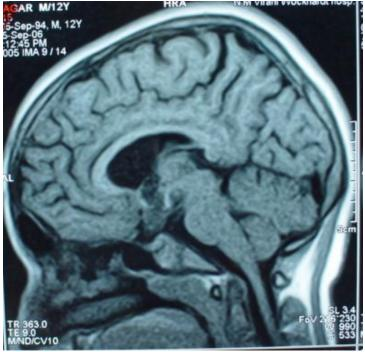

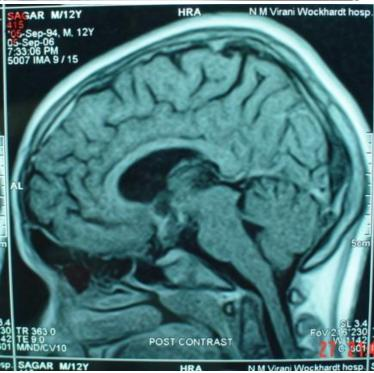

Post op 9 mths 05.09.2006

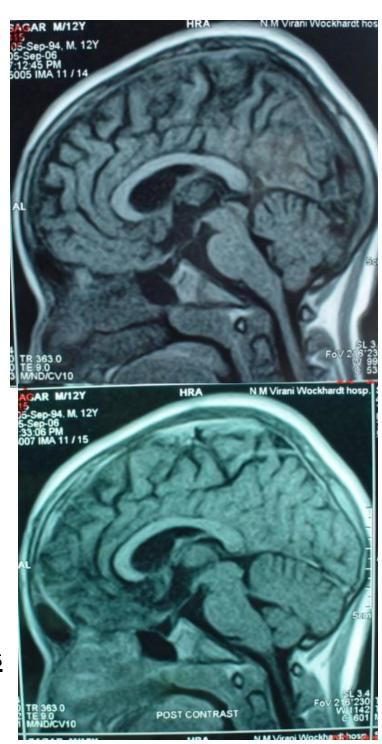

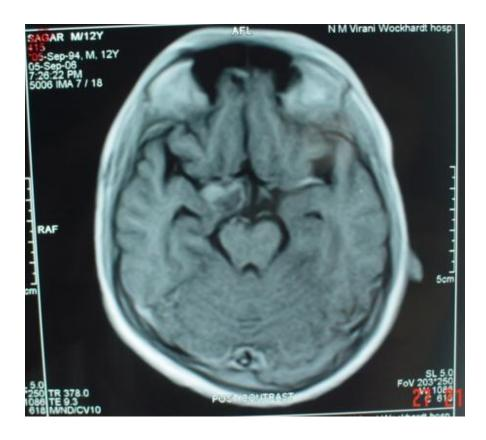

Post op 9 mths 05.09.2006

